



Ciprian OBER, Phd, Associate Professor, Resident of
European College of Veterinary Surgeons
Department of Surgery
Faculty of Veterinary Medicine Cluj-Napoca
Phone: 0040749262180
Email: ciprian.ober@usamvcluj.ro

Owner: Raluca

Patient: Luise, German Shepherd, about 10y old, female

Surgeon: Ciprian OBER, DVM, PhD, ResECVS

Anamnesis: difficult rising and movement

Physical exam: marked reduction of range of motion during bilateral hip joint maneuver; moderate pain at palpation of lumbosacral area; moderate hindlimbs muscle atrophy

Mammary tumors

Complementary exams: X Rays

Bilateral hip joint osteoarthritis with joint remodeling most probably consequence of hip dysplasia

Spondylosis deformans at lumbosacral area

Degenerative lumbosacral stenosis

CT scan of the thorax

Metastasis in the thorax are absent

Personal recommendations:

Surgery

Mastectomy for mammary tumors

Total hip replacement (gold standard)/femoral head and neck ostectomy/conservative management for hip displasia

Patient Name: Dan Raluca Luise
Sex: Female
DOB: 20090730
ID: PAT000546-1
Species: Canine
Breed: Ciobanesc German

Acq. Date: 20190730
Acq. Time: 115642
Exp. Index: 1618



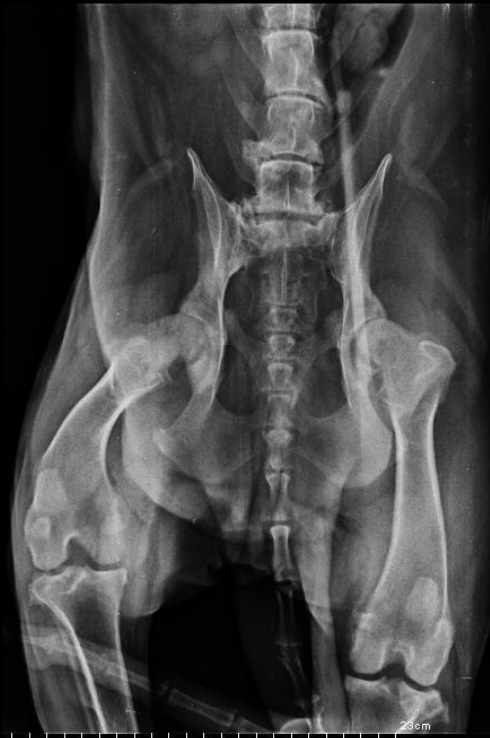

HIP
VD LARGE
Tech ID: operator

Scale: 0.25
Carestream Health R&D Hospital

Patient Name: Dan Raluca Luise
Sex: Female
DOB: 20090730
ID: PAT000546-1
Species: Canine
Breed: Ciobanesc German

Acq. Date: 20190730
Acq. Time: 120648
Exp. Index: 1614



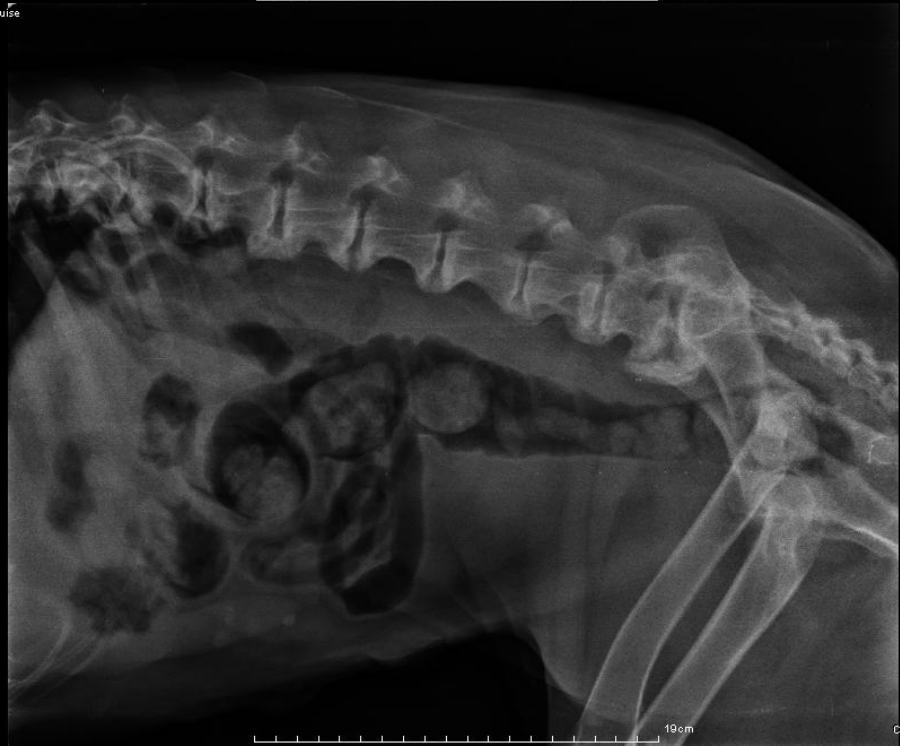

LS_SPINE
LATERAL
Tech ID: operator

Scale: 0.3
Carestream Health R&D Hospital